

Atypical Teratoid Rhabdoid Tumor in a Child: Case Report

Tumor teratóide rabdoide atípico em uma criança: relato de caso

Lucas Crociati Meguins¹ Ronaldo Brasileiro de Miranda Batista Fernandes¹ Adriana Giubilei Pimenta¹
Ricardo Lourenço Caramanti¹ Eliane Milharcix Zanovelo² Carmen Lúcia Penteadó Lancellotti²
Mário José Góes¹

¹ Departamento de Ciências Neurológicas, Hospital de Base da Faculdade de Medicina de São José do Rio Preto (FAMERP), São José do Rio Preto, São Paulo, Brazil

² Departamento de Patologia, Hospital de Base da Faculdade de Medicina de São José do Rio Preto (FAMERP), São José do Rio Preto, São Paulo, Brazil

Address for correspondence Lucas Crociati Meguins, MD, Hospital de Base da Faculdade de Medicina de São José do Rio Preto (FAMERP), Rua Pedro Palotta, 101/31B. São José do Rio Preto, São Paulo, Brazil CEP 15092-205 (e-mail: lucascrociati@hotmail.com).

Arq Bras Neurocir 2015;34:241–244.

Abstract

Atypical teratoid/rhabdoid tumor (ATRT) is a rare and aggressive type of embryonal tumor of the central nervous system (CNS) occurring in childhood. The present study aims to describe the case of a 16-year-old girl who presented with an occipital mass lesion that was diagnosed as ATRT. We present a brief review of the current knowledge of the treatment of this rare neoplasm. A previously healthy 16-year-old girl was referred after two episodes of partial complex seizure 2 weeks before admission. MRI showed a right parieto-occipital lesion with homogeneous contrast-enhancing and significant surrounding brain edema. The patient underwent uneventful surgical resection of the lesion and was discharged home on the fifth postoperative day. Pathologic examination revealed it to be ATRT. The patient was referred to chemotherapy and radiotherapy. After 6 months of follow-up, the patient remains free of seizure and disease progression. ATRT is a rare and aggressive disease. Therefore, early diagnosis and treatment may improve the patient's prognosis and quality of life.

Keywords

- ▶ atypical teratoid/rhabdoid tumor
- ▶ childhood
- ▶ embryonal tumor

Resumo

O tumor teratóide rabdoide atípico (TTRA) é um tipo de neoplasia rara, com comportamento maligno, que atinge o sistema nervoso central (SNC) de crianças. O objetivo do presente estudo é relatar o caso de uma paciente de 16 anos de idade admitida no nosso serviço com uma lesão occipital que revelou tratar-se de TTRA em estudo anatomopatológico. Uma paciente previamente hígida foi admitida no nosso serviço referindo ocorrência de dois episódios de crises convulsivas nas últimas 2 semanas. A ressonância magnética de crânio mostrou a presença de lesão occipital direita com captação homogênea do meio de contraste. A paciente foi submetida a cirurgia de ressecção da lesão expansiva sem intercorrências. A análise histopatológica

Palavras-chave

- ▶ tumor teratóide rabdoide atípico (TTRA)
- ▶ criança
- ▶ tumor embrionário

received
February 4, 2015
accepted
June 12, 2015

DOI <http://dx.doi.org/10.1055/s-0035-1560034>.
ISSN 0103-5355.

Copyright © 2015 by Thieme Publicações Ltda, Rio de Janeiro, Brazil

License terms



e imuno-histoquímica revelou tratar-se de TTRA. A paciente foi encaminhada para a realização de quimioterapia e radioterapia complementares ao tratamento cirúrgico. Após 6 meses de seguimento ambulatorial, a paciente encontra-se assintomática, sem recorrência das crises convulsivas e/ou progressão radiológica da doença. TTRA é uma doença rara e agressiva. Com isso, diagnóstico e tratamento antecipados podem aprimorar prognóstico e qualidade de vida dos pacientes.

Introduction

Atypical teratoid/rhabdoid tumor (ATRT) is a rare and aggressive type of embryonal tumor of the central nervous system (CNS) occurring in childhood.¹⁻³ The incidence of all embryonal tumors in the United States is 0.66/100,000 in persons 0 to 19 years old.⁴ ATRT commonly affects infants and young children, especially children younger than 3 years, and prognosis is generally poor.⁵ There is no standard treatment regimen for these tumors. Complete surgical resection is usually a challenge due to tumor location in the brain and young age at diagnosis. Additionally, radiation is often avoided in very young children due to severe neurocognitive late effects.⁶ Intensive chemotherapy regimens are currently under study, and no standard chemotherapy regimen exists for these patients.⁷

This study aims to describe the case of a 16-year-old girl who presented with an occipital mass lesion that was diagnosed as ATRT. We present a brief review of the current knowledge of the treatment of this rare neoplasm.

Case Report

A previously healthy 16-year-old girl was referred after two episodes of partial complex seizure 2 weeks before admission. Magnetic resonance imaging (MRI) showed a right parieto-occipital lesion with homogeneous contrast-enhanc-

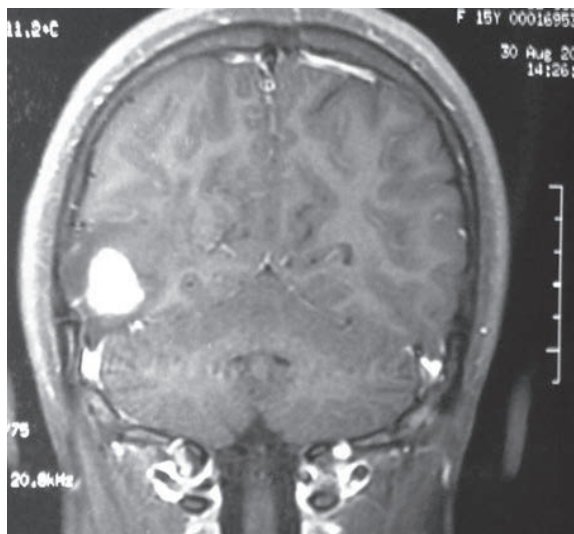

Fig. 1 MRI showing contrast enhancing right parieto-occipital nodular lesion.

ing (►Fig. 1) and significant surrounding brain edema. The patient underwent uneventful surgical resection of the lesion and was discharged home on the fifth postoperative day. Microscopically, a tumor containing primitive neuroectodermal and rhabdoid cells was detected (►Fig. 2). The rhabdoid component was composed of medium-sized, round to oval cells with eccentric nuclei, prominent nucleoli, and eosinophilic cytoplasm. Immunohistologically, the rhabdoid cells were immunoreactive with smooth muscle actin (SMA), epithelial membrane antigen (EMA), and vimentin, but negative with desmin. The small cell embryonal component expressed vimentin. Ki67 was detected to be 15%. The morphologic features were compatible with diagnosis of ATRT (►Fig. 3). The patient was referred to chemotherapy and radiotherapy. After 6 months of follow-up, the patient remains free of seizure and disease progression.

This case report was analyzed and approved by the Ethical Committee of our institution.

Discussion

ATRT was first described as a distinct of CNS rhabdoid tumor in 1987 and was further described in 1996.⁸ The updated World Health Organization (WHO) classification of CNS tumors in 2000 included ATRT for the first time.⁹ ATRT belongs to a wider group of malignant rhabdoid tumors, which also include rhabdoid tumors of the kidney and extrarenal rhabdoid, which may develop in the lung, liver, and soft tissues.^{10,11} Common features of malignant rhabdoid tumors are inactivation of *INI1* (also called *hSNF5/INI1/SMARCB1/BAF47*) gene located in the chromosome 22q11.2,¹² presence of rhabdoid cells, and unique immunohistochemistry results such as presence of vimentin, epithelial membrane antigen, smooth muscle actin, and glial fibrillary.¹³

The definitive diagnosis of ATRT relies on pathologic examination. However, clinical features of intracranial hypertension and some radiologic characteristics may help establish an adequate diagnosis. Although any part of the CNS may be involved, ATRT is mainly found in the posterior fossa.^{8,14,15} The left hemisphere is more prominently affected in older children and adults, and tumors may be located within or extending into the ventricles.¹⁶⁻¹⁸ Imaging features usually reveal large lesions, with precontrast computed tomography (CT) of an iso- or slightly hyperdense mass in relation to gray matter, with associated parenchymal edema calcification and hemorrhage.¹⁷⁻¹⁹ MRI findings usually show mixed signal intensity on T1- and T2-weighted images because of extensive

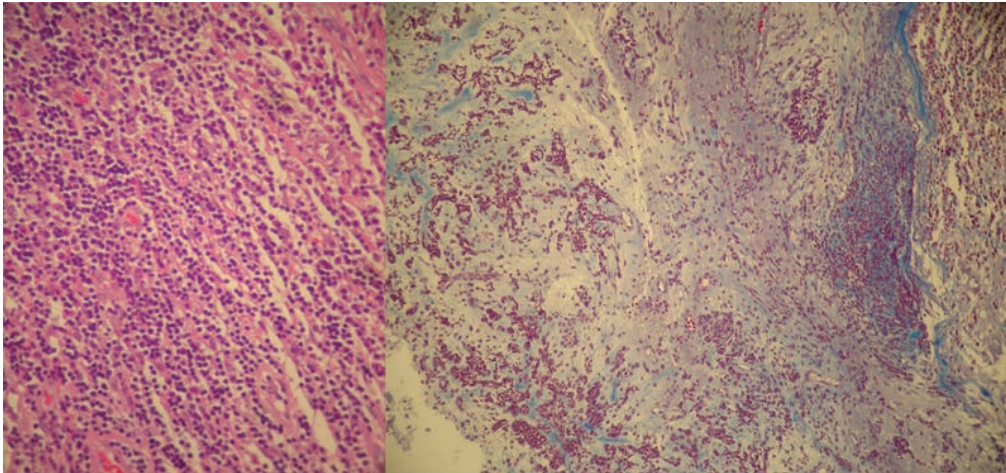

Fig. 2 Microscopic aspect of the tumor with rhabdoid eosinophilic cells and PNET-like cells.

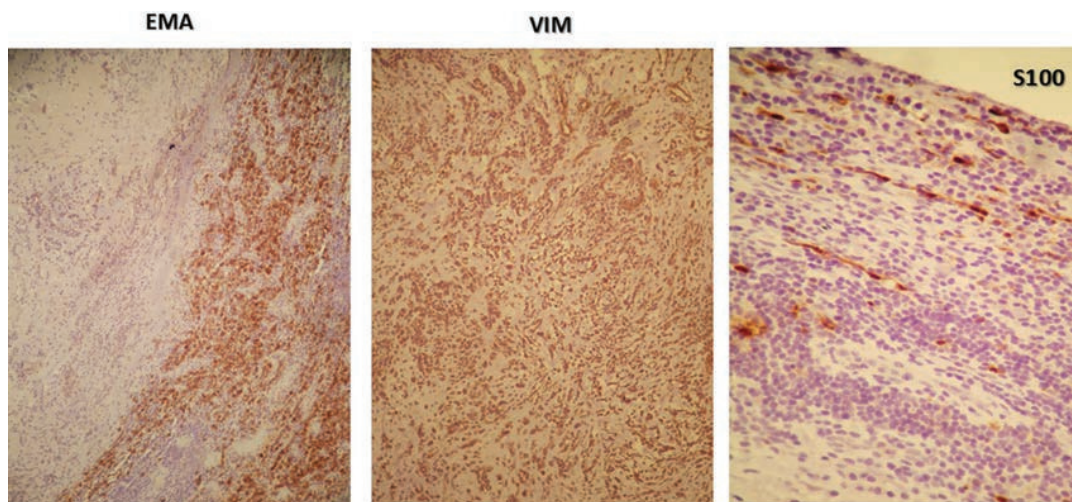

Fig. 3 Immunohistochemical study confirmed the characteristics of ATRT. Abbreviations: ATRT, atypical teratoid/rhabdoid tumor; EMA, epithelial membrane antigen.

necrosis and intratumoral hemorrhage.^{17,20} The solid component of the tumor is hypo- or isointense on T1-weighted images and iso- or hyperintense on T2-weighted images compared with gray matter and is also well enhanced on postcontrast CT and MRI.^{17-19,21}

Surgical treatment of ATRT has been proved as a favorable prognostic factor depending on the extension of resection. Gross total resection expanded median survival from 15 months (partial resection/biopsy) to 20 months.⁵ Chemotherapy and radiotherapy also demonstrated favorable survival outcome in patients with ATRT; however, these therapies have been used with limitation due to the adverse effects and high risk of neurocognitive impairment in patients younger than 3 years.^{5,12} In the present study, the patient was submitted to partial resection followed with radio- and chemotherapy. Our patient remains free of disease progression 6 months after surgery.

Conclusion

In conclusion, the present case highlights that ATRT is a rare and aggressive disease. Therefore, early diagnosis and treatment may improve the patient's prognosis and quality of life.

Consent Statement

Written informed consent was obtained from the patient for publication of this case report and any accompanying images. A copy of the written consent is available for review by the editor of this journal.

Conflict of Interest

The authors declare that they have no competing interests.

References

- 1 Güner G, Önder S, Söylemezoğlu F. Cytomorphological features of atypical teratoid/rhabdoid tumor: an account of 12 years' experience. *Diagn Cytopathol* 2014;42(10):856–862
- 2 Souki C, Abdel-Rhman M, Qasem A, Al-Hussaini M. Atypical teratoid rhabdoid tumor in adulthood. *Clin Neuropathol* 2014; 33(3):245–250
- 3 Al-Hussaini M, Dissi N, Al-Jumaily U, Swaidan M. Atypical teratoid rhabdoid tumor in childhood, 15 cases of a single institute experience. *Turk Patoloji Derg* 2014;30(1):43–54
- 4 Ostrom QT, Gittleman H, Farah P, et al. CBTRUS statistical report: primary brain and central nervous system tumors diagnosed in the United States in 2006–2010. *Neuro-oncol* 2013;15(Suppl 2): ii1–ii56
- 5 Hilden JM, Meerbaum S, Burger P, et al. Central nervous system atypical teratoid/rhabdoid tumor: results of therapy in children enrolled in a registry. *J Clin Oncol* 2004;22(14):2877–2884
- 6 Spiegler BJ, Kennedy K, Maze R, et al. Comparison of long-term neurocognitive outcomes in young children with acute lymphoblastic leukemia treated with cranial radiation or high-dose or very high-dose intravenous methotrexate. *J Clin Oncol* 2006;24(24):3858–3864
- 7 Ostrom QT, Chen Y, M de Blank P, et al. The descriptive epidemiology of atypical teratoid/rhabdoid tumors in the United States, 2001–2010. *Neuro-oncol* 2014;16(10):1392–1399
- 8 Rorke LB, Packer RJ, Biegel JA. Central nervous system atypical teratoid/rhabdoid tumors of infancy and childhood: definition of an entity. *J Neurosurg* 1996;85(1):56–65
- 9 Kleihues P, Cavenee W. *Tumours of the Nervous System: World Health Organization Classification of Tumours*. Lyon, France: IARC Press; 2000
- 10 Wick MR, Ritter JH, Dehner LP. Malignant rhabdoid tumors: a clinicopathologic review and conceptual discussion. *Semin Diagn Pathol* 1995;12(3):233–248
- 11 Lee HY, Yoon CS, Sevenet N, Rajalingam V, Delattre O, Walford NQ. Rhabdoid tumor of the kidney is a component of the rhabdoid predisposition syndrome. *Pediatr Dev Pathol* 2002;5(4):395–399
- 12 Caeiro C, Augusto I, Jaraquemada T, Sarmento C, Damasceno M. Tumor teratóide rabdóide atípico num adulto. Caso clínico e revisão da literatura. *Arquivos de Medicina* 2008;22(6):165–167
- 13 Bhattacharjee M, Hicks J, Langford L, et al. Central nervous system atypical teratoid/rhabdoid tumors of infancy and childhood. *Ultrastruct Pathol* 1997;21(4):369–378
- 14 Burger PC, Yu IT, Tihan T, et al. Atypical teratoid/rhabdoid tumor of the central nervous system: a highly malignant tumor of infancy and childhood frequently mistaken for medulloblastoma: a Pediatric Oncology Group study. *Am J Surg Pathol* 1998;22(9): 1083–1092
- 15 Cheng YC, Lirng JF, Chang FC, et al. Neuroradiological findings in atypical teratoid/rhabdoid tumor of the central nervous system. *Acta Radiol* 2005;46(1):89–96
- 16 Bambakidis NC, Robinson S, Cohen M, Cohen AR. Atypical teratoid/rhabdoid tumors of the central nervous system: clinical, radiographic and pathologic features. *Pediatr Neurosurg* 2002;37(2):64–70
- 17 Yoon CS, Chuang S, Jay V. Primary malignant rhabdoid tumor of the brain: CT and MR findings. *Yonsei Med J* 2000;41(1):8–16
- 18 Hanna SL, Langston JW, Parham DM, Douglass EC. Primary malignant rhabdoid tumor of the brain: clinical, imaging, and pathologic findings. *AJNR Am J Neuroradiol* 1993;14(1):107–115
- 19 Evans A, Ganatra R, Morris SJ. Imaging features of primary malignant rhabdoid tumour of the brain. *Pediatr Radiol* 2001; 31(9):631–633
- 20 Howlett DC, King AP, Jarosz JM, et al. Imaging and pathological features of primary malignant rhabdoid tumours of the brain and spine. *Neuroradiology* 1997;39(10):719–723
- 21 Tez S, Köktener A, Güler G, Ozişik P. Atypical teratoid/rhabdoid tumors: imaging findings of two cases and review of the literature. *Turk Neurosurg* 2008;18(1):30–34