

Images in Clinical Hematology

Anaplastic plasma cell myeloma — A morphological dilemma



Thulasi Raman Ramalingam *, Lakshman Vaidhyanathan , Prabu Pandurangan

Apollo Hospital, Chennai, India

ARTICLE INFO

Article history:

Received 26 May 2020

Accepted 29 June 2020

Available online 5 August 2020

A 59-year-old male presented with increased fatigability and features of renal insufficiency. His routine work up showed raised urea (317 mg/dL), creatinine (3.9 mg/dL), sodium (155 mEq/L) and LDH (1773 U/L). Hemogram revealed anemia (Hemoglobin = 7.5 g/dL) and thrombocytopenia (Platelet count = $120 \times 10^6/L$). Peripheral smear revealed leucoerythroblastic blood picture with occasional atypical cells. In view of the above smear picture, bone marrow aspiration (BMA) was done. BMA showed hypercellular particles with diminished trilineage hematopoiesis. Many large atypical pleomorphic cells with high nucleocytoplasmic ratio, basophilic cytoplasm, central to eccentric nucleus with irregular nuclear margin noted. Many such cells showed multinucleation and also nuclear lobation (Figure 1). Few large bizarre cells with abundant basophilic cytoplasm and multilobated nuclei simulating megakaryocytes were also noted. Some of the cells showed peripheral cytoplasmic flare. The possibility of plasma cell myeloma with anaplastic morphology was considered and Immunophenotyping by flowcytometry was done for confirmation. Flowcytometry showed 28.1% neoplastic plasma cells

expressing bright CD38 and CD138 along with CD56 (subset), CD28 and cytoplasmic lambda light chain restriction (Figure 2). They were negative for CD19 and CD20. Morphology and Immunophenotypic features were consistent with anaplastic plasma cell myeloma.¹ Free light chain assay also confirmed the lambda light chain restriction in neoplastic cells by high lambda (1771 mg/L) compared to kappa (10.1 mg/L) with ratio of 0.01. The patient was started on cyclophosphamide, bortezomib and dexamethasone, and currently under follow-up.

Anaplastic myeloma is a variant of plasma cell myeloma with an aggressive clinical behavior and poor outcome.¹ They can present as a diagnostic dilemma due to their strange morphology. They can mimic as high grade lymphoma or as a non hematopoietic malignancy by morphology. Anaplastic morphology may be seen at initial presentation or later as a progressive transformation of myeloma. Extramedullary infiltration is common.^{2,3} A constellation of clinical findings along with morphology, biochemical parameters and immunophenotype is mandatory for establishing the correct diagnosis.

* Corresponding author at: Department of Hematology, Apollo Cancer Centre, Chennai 600035, India.

E-mail address: drthulas31@gmail.com (T. Raman Ramalingam).

<https://doi.org/10.1016/j.htct.2020.06.013>

2531-1379/© 2020 Associação Brasileira de Hematologia, Hemoterapia e Terapia Celular. Published by Elsevier Editora Ltda. This is an open access article under the CC BY-NC-ND license (<http://creativecommons.org/licenses/by-nc-nd/4.0/>).

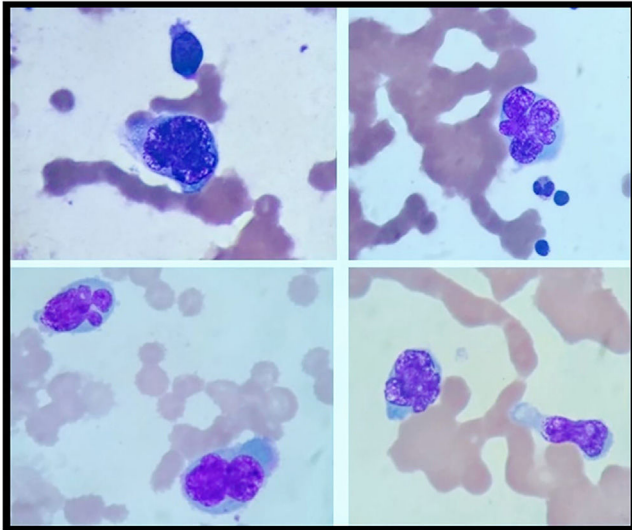

Figure 1 – Marrow aspirate showing pleomorphic plasma cells with basophilic cytoplasm and multilobated nuclei. Background RBCs show rouleau.

Conflicts of interest

The authors declare no conflicts of interest.

REFERENCES

1. Elsabah H, Soliman DS, Ibrahim F, Al-Sabbagh A, Yassin M, Moustafa A, et al. Plasma cell myeloma with an aggressive clinical course and anaplastic morphology in a 22-year-old patient: a case report and review of literature. *Am J Case Rep.* 2020;21:e920489-1-8.
2. Ichikawa S, Fukuhara N, Hatta S, Himuro M, Nasu K, Ono K, et al. Anaplastic multiple myeloma: possible limitations of conventional chemotherapy for long-term remission. *J Clin Exp Hematop.* 2018;58(1):39-42.
3. Harankhedkar S, Gupta R, Rahman K. Pleomorphic multinucleated plasma cells simulating megakaryocytes in an anaplastic variant of myeloma. *Turk J Haematol.* 2018;35(2):150-1.

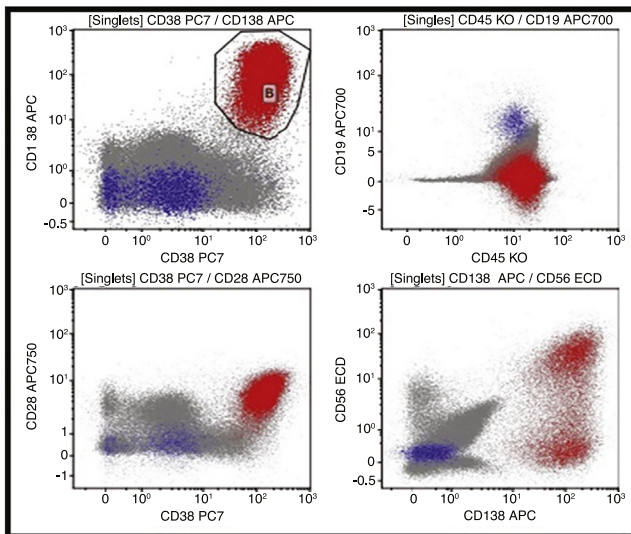

Figure 2 – Flowcytometry dot plots showing myeloma cells (red) expressing CD38, CD138 and CD56 (subset).